## Histopathological Study of Liraglutide on Renal Deterioration Progression Induced by Doxorubicin

Hayder Hussein Luaibi\*, Mustafa Ghazi Alabbassi\*\*, Israa Burhan Raoof\* \*Department of Clinical Laboratory Science, College of Pharmacy, Mustansiriyah University / Iraq \*\*Department of Pharmacology and Toxicology

DOI: https://doi.org/10.32947/ajps.19.04.0422

Article Info:	Abstract:
Received 22 Jul 2019 Accepted 18 Sep 2019	Podocyte injury is a major factor in many
Published 1 Nov 2019	renal diseases leading to proteinuria that causes the risk of developing kidney
Corresponding Author email: pharm.mustafa-alabbassi@uomustansiriyah.edu.iq	deterioration. Glomerulosclerosis and tubulointerstitial fibrosis are the main
orcid: https://orcid.org/0000-0001-8923-0264	histopathological feature as consequence of inflammation and apoptosis a result of

long period of tubular protein load. Liraglutide an incretin hormone (GLP-1) analogue has effective as glycemic control in patient with type 2 diabetes. In recent years, liraglutide appear protected mechanism against inflammation and apoptosis for many tissues through GLP-1 receptor (GLP-1R) activation unrelated with glycemic control. 36 animal Wister rats used in this experiment, first group include 12 rats set as control group received just the normal saline, while second group include 24 rats induced podocyte injury by doxorubicin single dose and third group treated either normal saline or liraglutide (200  $\mu$ g /kg/day I.P) for 28 days. Histopathological study is used to assess the protected effect of liraglutide on podocyte injury induced in male rats through three main histopathological changes (glomerulosclerosis, tubular damage, inflammatory infiltration) by Hematoxylin and eosin staining. In this study treatment group(C) with liraglutide appeared significant decreased (P< 0.05) in glomerulosclerosis, tubulointerstitial, and inflammatory infiltration after 28 day of treatment. In conclusion, liraglutide is effective in reducing inflammation and apoptosis which associate with chronic renal development as well as renoprotection by glycemic control which is indirectly effect.

Key words: Glomerulosclerosis, liraglutide, podocyte injury, tubulointerstitial inflammation.

دراسة التشريح المرضي لدواء الليراغلوتايد على تطور التدهور الكلوي المستحث بالدوكسوروبيسين حيدر حسين لعيبي\* مصطفى غازي العباسي\*\* أسراء برهان رؤوف\* \* فرع العلوم المختبرية السريرية/كلية الصيدلة ـالجامعة المستنصرية \*\*فرع الادوية والسموم/كلية الصيدلة ـالجامعة المستنصرية

الخلاصة:

تعد أصابة الخلية podocyte injury عاملا رئيسيا لكثير من أمراض الكلى التي تؤدي الى ظهور بروتين البول وتشكل خطرا كبيرا في تدهور الكلى. يعتبر التصلب الكبيبي الكلوي والتليف الانبوبي السمة المرضية الرئيسة لهذه الإصابة نتيجة الالتهاب وموت الخلايا المبرمج الذي سببه بقاء البروتينات لفترات طويلة داخل الانبوب الكلوي دواء الليراغلوتايد مشابه الالتهاب وموت الخلايا المبرمج الذي سببه بقاء البروتينات لفترات طويلة داخل الانبوب الكلوي دواء الليراغوت دواء الليراغوتينية لهذه الإصابة نتيجة الالتهاب وموت الخلايا المبرمج الذي سببه بقاء البروتينات لفترات طويلة داخل الانبوب الكلوي دواء الليراغلوتايد مشابه لهرمون (GLP-1) له تأثير فعال في السيطرة على نسبة السكر في الدم لدى المرضى الذين يعانون من مرض السكري من النوع الثاني . في السنوات الأخيرة ، أظهر الليراغلوتايد آلية حماية صد الالتهاب وموت الخلايا المبرمج الأخيرة م السيطرة على نسبة السكر في الدم لدى المرضى الذين يعانون من مرض السكري من النوع الثاني . في السنوات الأخيرة ، أظهر الليراغلوتايد آلية حماية صد الالتهاب وموت الخلايا المبرمج الأخيرة م الليراغلوتايد ألية عماية من المرضى الذين يعانون من مرض السكر من المرض الكرم من النوع الثاني . في السنوات الأخيرة ، أظهر الليراغلوتايد آلية حماية صد الالتهاب وموت الخلايا المبرمج لكثير من النوع الثاني . في السنوات الأخيرة ، أظهر الليراغلوتايد الية حماية صد الالتهاب وموت الخلايا المبرمج الألي الألنوج الألنوج الألية بالتحكم في نسبة السكر في الدم . ٣

ويستر تم استخدامها في هذه التجربة ،المجموعة الأولى شملت ١٢ جرذ كمجموعة سيطرة وتتلقى فقط المحلول الملحي ، في حين المجموعة الثانية شملت ٢٤ جرذ باصابة (podocyte) بجرعة واحدة من دوكسوروبيسين والمجموعة الثالثة تعطى إما محلول الملحي أو ليراغلوتيد (٢٠٠ ميكروغرام / كغ / يوم) داخل الصفاق لمدة ٢٨ يومًا . تُستخدم دراسة التشريح المرضي لتقييم تأثير الليراغلوتايد في الحماية من الأثار المترتبة بعد اصابة(podocyte injury) في ذكور الجرذان من خلال تقييم ثلاثة متغيرات رئيسية في التشريح المرضي (تصلب الكبيبات والتلف الأنبوبي والتسلل الالتهابي) بواسطة صبغة (H&E). في هذه الدراسة مجموعة المعالجة بالليراغلوتيد تظهر انخفاض واضح في تصلب الكبيبات ، تسلل الأنبوب الخلالي ، والالتهابات بعد ٢٨ يومًا من العلاج. الاستنتاجات ،الليراغلوتايد فعال في الحدمن الالتهاب وموت الخلايا المبرمج مع تطور مرض الكلى المزمن بالاضافة الى حمايته اللى بشكل غير مباشر عن طريق التحكم في نسبة السكر في الدر

# Introduction

Podocyte injury is a major factor in many renal diseases leading to proteinuria that causes the risk of developing kidney deterioration<sup>[1]</sup>. The glomerular filtering barrier (GFB) is composed of three crucial parts endothelium, glomerular basement membrane (GBM) and podocytes. Renal tubular absorption, secretion and final composition of urine are mainly depending on the stability of GFB<sup>[2]</sup>. Podocytes are terminally separated natural cells that adhere strongly to GBM and supply epithelial insurance coverage to the surface of glomerular capillaries<sup>[3]</sup>.it is composed from system of connected fiber protein and attached each other by slit diaphragms that is consider avital part for filtration selectivity in glomerular filtration barrier (GFB) system <sup>[4]</sup> .In addition, podocyte in maintenance of GBM have a role integrity by regulating turnover of extracellular matrix, intracapillary pressure, endothelial modulation and mesangial cell by vascular endothelial growth factors (VEGF)<sup>[5]</sup>. Podocyte injury is the major contributor of proteinuria in diabetic nephropathy pathogenesis which mostly created by excessive formation of reactive oxygen species <sup>[6,7]</sup>. Several Study showed the inverse correlation between Podocyte number and proteinuria in patient with early diabetic type  $1\&2^{[8,9]}$ . Long period of protein load in the tubule especially albumin is the major factor that responsible of renal deterioration <sup>[10]</sup>. One of the suggested mechanisms for the harmful effects of proteinuria is the high

albumin loaded in the renal tubule stimulating epithelial cells to generate fibrogenic pro-inflammatory and [11] Furthermore, molecules albumin toxicities which induce to conjugate fatty acid with abumin in the lumen viewd high levels of fatty acids an essential factor of tubulointerstitial injury and albumin overload <sup>[12]</sup>. Glomerulosclerosis and tubulointerstitial fibrosis are the main histopathological feature in progression of chronic kidney disease characteried by exceessive deposition of protein in the extracellular matrix (ECM) of interstitial tubule and glomeruli as consequence of inflammation and apoptosis as result of long period of tubular protein load which ended mainly with renal failure <sup>[13,14]</sup>. Myofibroblast is the main sources of ECM in the tissue scar which is express  $\alpha$ smooth muscular tissue actin ( $\alpha$ -SMA) on surface<sup>[15]</sup>. It was found mainly in the interstitium come from fibroblasts and pericytes in the interstitium<sup>[16]</sup>. Significant cellular changes in tubulointerstitial fibrosis includes:peritubular infiltration of inflammatory cell .myofibroblast activation and ECM accumulation and finally tubular atrophy <sup>[17]</sup>. In vitro model, incubated proximal tubule cells with high concentration of albumin can stimulate profibrotic proinflammatory molecules TNF-alpha,TGF-β, MCP-1 and (IL-8)<sup>[18]</sup>. interleukin-8 These proinflammatory cell recruitment the signal of inflammation by chemtotactic inflammatory molecule from vasular such as monocytes/macrophages, lymphocytes, dendritic cells (DCs) as well as mast cells

الكلمات المفتاحية: تصلب كبيبات الكلى اللير اغلوتايد أصابة خلية الخلاء التليف الانبوبي

caused increased oxidative stress and fibrogenic cytokines with growth factors <sup>[18]</sup> Complying with profibrotic cytokine and mechanical tension, the interstitial fibroblasts undergo phenotypic change in to myofibroblasts by expressing  $\alpha$ SMA, as well as they begin to create a huge amount of ECM components, when stimulated with cytokines, both myofibroblasts and fibroblasts the capability have to [19] The compostion proliferate of extracelluar matrix protein are Fibronectin and type1 and 3 of collagen<sup>[20]</sup>.doxorubicin as toxic agent used for induction of podocyte injury by direct effect on podocyte with proteinurea after 48 hour and peak after 14 day [21]. Liraglutide as GLP-1 analogue used a glycemic control by insulin secretion in response of GLP-1R activation<sup>[22]</sup>. Regarding of hypoglycemic role, recent studies explored that GLP-1 is anti-inflammatory, antioxidative,

neurogenerative and vascular protective in the kidney, it is influenced on the different cellular pathway with protect against apoptosis sequence<sup>[23-25]</sup>.

# **Material and Methods:**

Thirty-six of wister rats with age over eight weeks were used and placed in the animal house of pharmacy college in Al -Mustansiriyah university after applied ethical committee. Each four animal was kept in the plastic cage with dimensions (20x25x35cm)and colored for distinguished. Acclimatization of animals at room temperature 20-22 <sup>0</sup>C and normal dark / light for 1 week in addition to animal were checked by general examination before beginning. Rats were divided into three groups (12 rats / group), see table (1) for protocol of research design

Group	No.	Treatment	Duration
A (control)	12	Single dose 0.5ml/kg normal saline intraperitoneal wait for 14 days then for four weeks. Single dose 7.5mg/kg of doxorubicin	Six weeks
B (Induction)	12	administered intraperitoneal wait for 14 days then administered 0.5ml/kg normal saline intraperitoneal for four weeks	Six weeks
C (treatment)	12	Single dose 7.5mg/kg of doxorubicin administered intraperitoneal wait for 14 days then received 200µg/kg/day intraperitoneal liraglutide in 0.5ml/kg normal saline four weeks.	Six weeks

 Table (1): The protocol of research design

At the end , animal aneasthesized with ketamine and xylazine as coctail in dose (100 mg/kg ketamine plus 10 mg/kg xylazine) injected intramuscular and kidneys removed and euthanized by decapitation and placed tissue in formalin10% as neutral buffer .finally,

pass tissue in process and paraffin ended with tissue block then section with ((4um) thickness and staining with haematoxyllin & eosin . Renal histology is assessed according to the modified scoring system <sup>[26]</sup> at x40 magnification using an Olympus BX-41 microscope (Olympus optical

co.Ltd.,japan)	for		three	models
(glomerulosclero	osis	,	tubulo	interstitial

damage and inflammatory infiltration ), illustrated in the Table (2) :

Scorin g	Glomerulosclerosis	Tubular damage	Inflammatory infiltration	
5				
0	Normal glomerulus	Normal tubules and interstitium	Normal glomeruli,	
0	Normai giomerutus	Normal tubules and interstitutin	tubule and interstitium	
1	Thickening of the	Brush boarder loss or tubular dilation	Inflammatory cell	
1	basement membrane	in $< 25\%$ of the field view (fv)	< 25% fv	
2	····:1.1 < 25.0/	Tubular dilation, atrophy and cast in	Inflammation	
2	mild<25%	< 50% fv	< 50% fv	
2	Severe segmental >50%	Tubular and interstitial damage		Inflammation
3		< 75% fv	< 75%	
4	Diffuse hyalinosis and	Tubular atrophy, dilation, cast and	Inflammation	
4	collapse	fibrosis in >75% fv	> 75%	
<b>♦</b> G	lomerular score for each ani	mal as the mean of 100 glomeruli.		

#### Table (2)<sup>[26]</sup>: scoring of renal morphology.

★ Tubular was assessment as score of mean for 10 field view (fv) in semi quantitative way.

✤ Inflammatory score as mean of 10 field view (fv)

#### **Statistical analysis**

Data was analyzed by multiple software program like medical, microsoft excel 2010 and statistical packages for social sciences (Spss-23). It was including Mean± Standard error, mean value compared between groups by ANOVA followed by Tukey test <sup>[27].</sup> P-value expressed as significant when it was equal to or less than 0.05 and highly significant when it was equal to or less than  $0.01^{[28]}$ .

### **Results :**

Histopathological study is used to assess the effect of liraglutide on podocyte injury induced in male Rats through three main (glomerulosclerosis, features tubular damage, inflammatory infiltration). Hematoxylin and eosin were used for staining, all data of scoring was expressed as M±SEM. In glomerulosclerosis score, induction group(B) appeared significant increased (P< 0.05) in thickness of basement membrane of glomerulus as compared with control(A) and treatment(C) groups while after 28 days of liraglutide treatment group(C) was

showed significant decreased (P < 0.05)) in the thickness of basement membrane of some animal group when compared with induction group(B) as positive control however mean value of treatment group still significantly higher (P< 0.05) as comparison with control group (A), Table (3) figure (1,4,5,6). In the other hand, tubular damage score in the group B showed significant increased ( P < 0.05 ) deterioration in the tubule as cast ,tubular when atrophy and tubular damage compared with other groups while group C appeared significant improvement (P < 0.05) than group B after 4 week of I.P liraglutide treatment however mean value of group C still significantly higher( P< 0.05 )as comparison with group A, Table (3) and Figure (2,4,5,6).

Inflammatory infiltration concen-tration in the group B was noticed significant increased (P < 0.05) as compared with other groups, while treatment with I.P liraglutide for 28 days was appeared significant decreased (P < 0.05) in the inflammatory cell than group B but group C still significant higher (P < 0.05) as

	inflamr	natory	infiltı	ation.		
	A. Gl	omeru	losclei	rosis		
Score of his	topathology	0	1	2	3	4
	N=10	10	0	0	0	0
Group A	M±SEM	0 <sup>b,c</sup>				
Group B	N=10	0	9	1	0	0
	M±SEM	1.10±0.1 <sup>a,c</sup>				
Crown C	N=10	3	7	0	0	0
Group C	M±SEM	0.7±0.15 <sup>a,b</sup>				
	B. 7	[ubula]	r dam	age		
Score of his	topathology	0	1	2	3	4
Group A	N=10	10	0	0	0	0
	M±SEM			0 <sup>b</sup>	, <b>с</b>	
Group B	N=10	0	0	1	6	3
	M±SEM			$3.20 \pm 0$	0.20 <sup>a,c</sup>	
Group C	N=10	0	4	6	0	0
	M±SEM			$1.6 \pm 0.$	.16 <sup>a,b</sup>	
	C. Inflar	nmato	ry infi	ltratior	1 I	
Score of his	topathology	0	1	2	3	4
Group A	N=10	10	0	0	0	0
	M±SEM	0 b,c				
Group B	N=10	0	0	4	5	1
	M±SEM	2.40± 0.22 <sup>a,c</sup>				_
Group C	N=10	0	5	5	0	0
Group C	M±SEM	1.50± 0.16 <sup>a,b</sup>				

comparison with group A, Table (3) , Figure (3,4,5,6). **Table (3): Histopathological scoring of glomerulosclerosis, tubular damage, and** inflammatory infiltration.

Data expressed as Mean± Standard error of mean (SEM), Group A = control, Group B = induction, Group C = treatment. Number of animals for each group = 10. <sup>a</sup> Significantly different when compared with group A at P < 0.05.<sup>b</sup> Significantly different when compared with group B at P < 0.05.<sup>c</sup> Significantly different when compared with group C at P < 0.05.

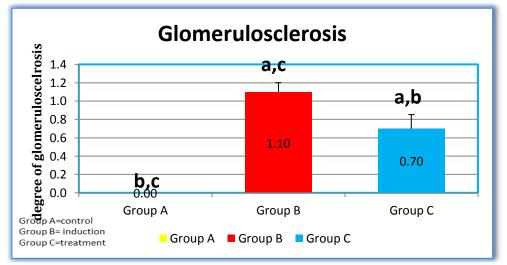

Figure (1) : Bar chart display the differences in the mean of glomerulosclerosis score for all studied groups, data expressed as mean  $\pm$ SEM. a Significantly different when compared with group A at P < 0.05,b Significantly different when compared with group C at P < 0.05.

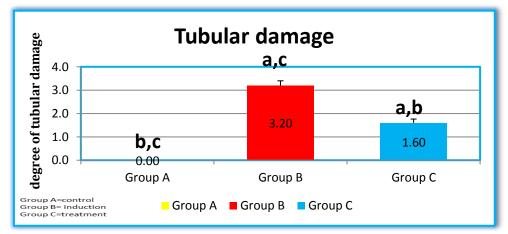

Figure (2): Bar chart display the differences in the mean of Tubular damage score for all studied groups, data expressed as mean ±SEM. <sup>a</sup> Significantly different when compared with group A at P < 0.05, <sup>b</sup> Significantly different when compared with group B at P < 0.05, <sup>c</sup> Significantly different when compared with group C at P < 0.05.

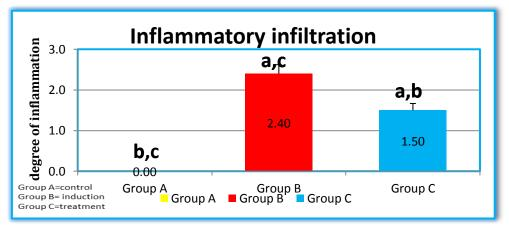

Figure (3): Bar chart display the differences in the mean of inflammatory infiltration score for all studied groups, data expressed as mean  $\pm$ SEM. <sup>a</sup> Significantly different when compared with group A at P < 0.05, <sup>b</sup> Significantly different when compared with group B at P < 0.05, <sup>c</sup> Significantly different when compared with group C at P < 0.05.

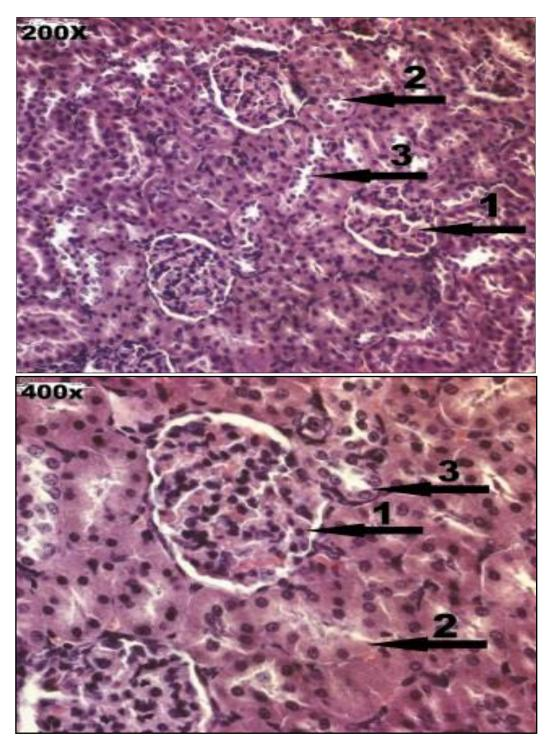

Figure (4): light microscopic section of group A stained by by H &E which apparently normal black arrow (show 1: glomerulous, 2: proximal tubule, 3: distal tubule) at magnification 200X, 400x respectively.

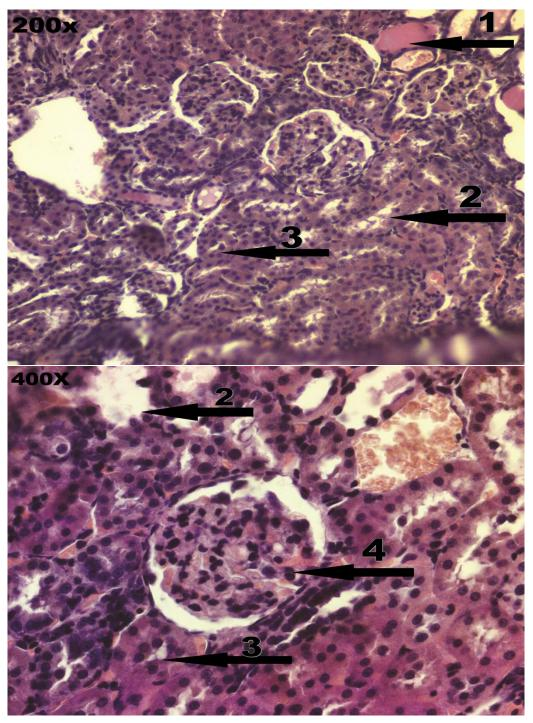

Figure (5) : light microscopic section of group B stained by by H &E which show score 1 as thickening in the basement membrane for glomerulous (arrow 4)and score 3 for tubular damage as cast (arrow 1),tubular dilation (arrow 2)and tubular atrophy (arrow 3) in <75% of field view at magnification 200X, 400x respectively.

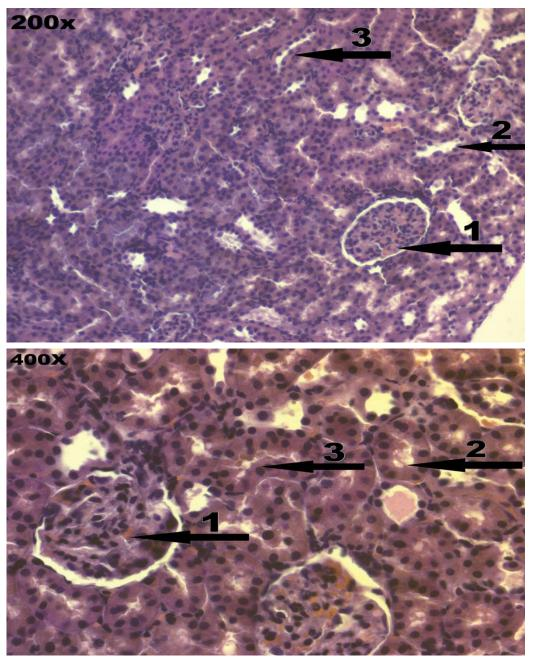

Figure (6): Light microscopic section of group C stained by by H &E which show score 1 as thickening in the basement membrane for glomerulous (arrow 1)and score 2 for tubular damage as some loss brush boarder tubular dilation (arrow 2) in < 50% of field view and some show brush boarder present (arrow 3)at magnification 200X, 400x respectively.

# Discussion

Glomerulosclerosis and tubulointerstitial damage are the main feature of CKD progression, different stimulation of these deterioration is reflected by Podocyte injury <sup>[29]</sup>. histological changes in the glomeruli starting from defect in podocyte

number with increase in the thickening of GBM which is the first step for glomerulosclerosis, followed by mesangial expansion and accumulation of ECM ended with haylinosis, these changes can exhibit with many diseases especially in diabetic nephropathy along with several years of disease <sup>[30]</sup>. The tubulointerstitial playing an essential role in progression

pathway consist of eighty percent of renal <sup>[31]</sup>. Tubular proteinuria is the one of many stimuli that cause injury for this region as consequence of loss in podocytes <sup>[32]</sup>. Histological change of (tubular dilation, tubular atrophy and cast, inflammatory interstitial infiltration. damage and fibrosis) were used to determine the tubulointerstitial injury <sup>[33]</sup>. In this study, Doxorubicin as toxic agent used to simulate these changes as model for CKD histologically, in male rats, in glomerulosclerosis was appeared thickness in the basement membrane and advance stage for tubulointerstitial injury with approximately 70% of field with intense of inflammatory infiltration. The study does not appear complete destruction and even fibrosis because it takes at least 3 months of induction, so the evaluation of treatment depends on the improvement in the parallel induction by doxorubicin model. Administration of liraglutide as treatment for induced glomerulopathy revealed a significantly reduced of glomerulosclerosis and tubular damage score in addition to reduce inflammatory infiltration in renal tissue that agree with Fujita H et al. study(2014) who was found that GLP-1 receptor in the glomeruli has a role in the mesengial reduction expansion and albuminurea when treated with liraglutide as agonist for this receptor <sup>[24]</sup> and line with Katagiri D et al. study (2013) who was reported the effectiveness of GLP-1 in the amelioration of tubular injury induced by cisplatin through upregulation these receptor in proximal tubule <sup>[34]</sup> and corresponds with Li K.Y et al. (2018), who was illustrated the effect of liraglutide in CKD progression through attenuation of renal fibrosis<sup>[35]</sup>.These results compatable with the protective effect of liraglutide on diabetic nephropathy renal tissue in progression <sup>[36-38]</sup>. however, some clinical cases exposed further study of AKI from treatment with exenatide and liraglutide [39,40]. Glomerulonephritis induced bv doxorubicin characterized by is proteinuria, hypoalbuminaemia and

dyslipidaemia. Proteinuria is observed after 48 hours of induction and peak is noticed after 14 day with significant increased levels of serum creatinine and [41] blood urea Doxorubicin is administrated in vivo in related to several metabolites and according to generate reactive oxygen species which induced nephrotoxicity by several mechanism such as lipid peroxidation, genomic DNA fragmentation . superoxide dismutase <sup>[42,43]</sup>.Also, (SOD) and apoptosis Doxorubicin playing role as direct toxic effect on the renal which leading to glomerular congestion and acute tubular necrosis may complicated to renal dysfunction<sup>[44]</sup>. in this study, doxorubicin histological changes (tubular showed dilation. tubular atrophy and cast. inflammatory infiltration, interstitial damage) after 14 day of induction which that agree with previous studies on doxorubicin used as a model for CKD progression.

## **Conclusion:**

Liraglutide showed protective effect on renal tissue deterioration induced by doxorubicin as model of injury by mechanism unrelated with glycemic control such as anti-inflammatory and antiapoptosis effect.

#### Acknowledgement

The researcher thanked the Faculty of Pharmacy, Mustansiriyah University for supporting this article.

### **References:**

- 1- Asanuma K. The role of podocyte injury in chronic kidney disease. Nihon Rinsho Men'eki Gakkai kaishi. Japanese journal of clinical immunology. 2015;38(1):26-36.
- 2- Anil Kumar P, Welsh GI, Saleem MA, Menon RK. Molecular and cellular events mediating glomerular podocyte dysfunction and depletion in diabetes mellitus. Frontiers in endocrinology. 2014; 5:151.

- 3- Yuan H, Takeuchi E, Salant D. Podocyte slit-diaphragm protein nephrin is linked to the actin cytoskeleton. American Journal of Physiology-Renal Physiology. 2002;282(4): F585-F591.
- 4- Assady S, Alter J, Axelman E, Zohar Y, Sabo E, Litvak M, et al. Nephroprotective effect of heparanase in experimental nephrotic syndrome. PloS one. 2015;10(3): e0119610.
- 5- Matovinović MS. 3. Podocyte Injury in Glomerular Diseases. EJIFCC. 2009;20(1):21.
- 6- Khazim K, Gorin Y, Cavaglieri RC, Abboud HE, Fanti P. The antioxidant silybin prevents high glucose-induced oxidative stress and podocyte injury in vitro and in vivo. American Journal of Physiology-Renal Physiology. 2013;305(5): F691-F700.
- 7- Susztak K, Raff AC, Schiffer M, Böttinger EP. Glucose-induced reactive oxygen species cause apoptosis of podocytes and podocyte depletion at the onset of diabetic nephropathy. Diabetes. 2006;55(1):225-233.
- 8- Luan B, Sun C. Protective effects of dimedone pyrone on podocytes in rats with diabetic nephropathy. Tropical Journal of Pharmaceutical Research. 2015;14(9):1643-1649.
- 9- Lin JS, Susztak K. Podocytes: the weakest link in diabetic kidney disease? Current diabetes reports. 2016;16(5):45.
- 10- Jia Y, Sun Y, Weng L, Li Y, Zhang Q, Zhou H, et al. Low molecular weight fucoidan protects renal tubular cells from injury induced by albumin overload. Scientific reports. 2016; 6:31759.
- 11- Liu D, Wen Y, Tang T-T, Lv L-L, Tang R-N, Liu H, et al. Megalin/cubulin-lysosome-mediated albumin reabsorption is involved in the tubular cell activation of NLRP3 inflammasome and tubulointerstitial inflammation. Journal of Biological

Chemistry. 2015;290(29) :18018-18028.

- 12- Zuo N, Zheng X, Liu H, Ma X. Fenofibrate, a PPARα agonist, protect proximal tubular cells from albuminbound fatty acids induced apoptosis via the activation of NF-kB. International journal of clinical and experimental pathology. 2015;8(9):10653.
- 13- Parrish AR. The cytoskeleton as a novel target for treatment of renal fibrosis. Pharmacology & therapeutics. 2016; 166:1-8.
- 14- Hewitson TD, Holt SG, Smith ER. Progression of tubulointerstitial fibrosis and the chronic kidney disease phenotype–role of risk factors and epigenetics. Frontiers in pharmacology. 2017; 8:520.
- 15- Hinz B. Myofibroblasts. Experimental eye research. 2016; 142:56-70.
- 16- Falke LL, Gholizadeh S, Goldschmeding R, Kok RJ, Nguyen TQ. Diverse origins of the myofibroblast implications for kidney fibrosis. Nature Reviews Nephrology. 2015;11(4):233.
- 17- Liu Y. Cellular and molecular mechanisms of renal fibrosis. Nature Reviews Nephrology. 2011;7(12):684.
- 18- Lan HY. Diverse roles of TGF- $\beta$ /Smads in renal fibrosis and inflammation. International journal of biological sciences. 2011;7(7):1056.
- 19- Strutz F, Zeisberg M. Renal fibroblasts and myofibroblasts in chronic kidney disease. Journal of the American Society of Nephrology. 2006;17(11):2992-2998.
- 20- Bae YS, Ha HJ, Lee KI, Song KH. Composition for treating kidney disease comprising pyrazole derivative. Google Patents; 2018.
- 21- Lee VW, Harris DC. Adriamycin nephropathy: a model of focal segmental glomerulosclerosis. Nephrology. 2011;16 (1):30-38.
- 22- Nauck MA, Meier JJ. Incretin hormones: their role in health and

disease. Diabetes, Obesity and Metabolism. 2018;20(S 1):5-21.

- 23- Abdulellah FM, Al-abbassi MG, Shakur DAa. Evaluation of Liraglutide Effect on Serum Adipocytokines of Adults Male Wistar Rats with Insulin Resistance That Induced by High Fat Diet Al-Mustansiriyah Journal for Pharmaceutical Sciences 2018;18(2):122-132.
- 24- Fujita H, Morii T, Fujishima H, Sato T, Shimizu T, Hosoba M, et al. The protective roles of GLP-1R signaling in diabetic nephropathy: possible mechanism and therapeutic potential. Kidney international. 2014;85(3):579-589.
- 25- Obaidy MMA-, Mustafa Ghazi Anabasis, Alsaraafb KM. Abdulkareem AH. Potential Theraputic Effect of Liraglutide in Male Rats Parkinsonn'Disease Model Al-Mustansiriyah Journal for PharmaceuticalSciences 2017;17(2): 15-21.
- 26- Szalay CI, Erdélyi K, Kökény G, Lajtár E, Godó M, Révész C, et al. Oxidative/nitrative stress and inflammation drive progression of doxorubicin-induced renal fibrosis in rats as revealed by comparing a normal and a fibrosis-resistant rat strain. PLoS One. 2015;10(6): e0127090.
- 27- Kim H-Y. Analysis of variance (ANOVA) comparing means of more than two groups. Restorative dentistry & endodontics. 2014;39(1):74 -77.
- 28- Daniel WW, Cross CL. Biostatistics: a foundation for analysis in the health sciences. 10th ed: Wiley; 2013.
- 29- Jefferson JA, Shankland SJ. The pathogenesis of focal segmental glomerulosclerosis. Advances in chronic kidney disease. 2014;21(5):408-416.
- 30- Fioretto P, Mauer M. Histopathology of diabetic nephropathy. Seminars in nephrology: Elsevier; 2007. p. 195-207.

- 31- Hodgkins KS, Schnaper HW. Tubulointerstitial injury and the progression of chronic kidney disease. Pediatric nephrology. 2012;27(6):901-909.
- 32- Nolin AC, Mulhern RM, Panchenko MV, Pisarek-Horowitz A, Wang Z, Shirihai O, et al. Proteinuria causes dysfunctional autophagy in the proximal tubule. American Journal of Physiology-Renal Physiology. 2016;311(6): F1271-F1279.
- 33- Wang C-J, Shen Y-J, Chen K, Bao X-R. The Protective Effect of Danhong Tubulointerstitial Fibrosis on is Associated with Suppression of Angiotensin II and Transforming Growth Factor  $\beta$  in the Kidney. Journal of Integrative Nephrology and Andrology. 2016;3(3):84.34. Katagiri D, Hamasaki Y, Doi K, Okamoto K, Negishi K, Nangaku M, et al. Protection of glucagon-like peptide-1 in cisplatin-induced renal injury elucidates gut-kidney connection. Journal of the American Society of Nephrology.
- 2013;24(12):2034-2043.
  34- LI, Ya-Kun, et al. The glucagon-like peptide-1 (GLP-1) analog liraglutide attenuates renal fibrosis. Pharmacological research, 2018, 131: 102-111.
- 35- RAMZY, Maggie M., et al. Therapeutic effect of liraglutide on expression of CTGF and BMP7 in induced diabetic nephropathy. Journal of cellular biochemistry, 2019.
- 36- ZHOU, Sai-Jun, et al. Liraglutide ameliorates injury renal in streptozotocin-induced diabetic rats by activating endothelial nitric oxide synthase activity via the downregulation of the nuclear factor-kB pathway. Molecular medicine reports, 2014, 10(5): 2587-2594.
- 37- FUJITA, Hiroki, et al. The protective roles of GLP-1R signaling in diabetic nephropathy: possible mechanism and

therapeutic potential. Kidney international, 2014, 85(3): 579-589.

- 38- Kaakeh Y, Kanjee S, Boone K, Sutton J. Liraglutide-induced acute kidney injury. Pharmacotherapy: The Journal of Human Pharmacology and Drug Therapy. 2012;32(1): e7-e11.
- 39- Gariani K, de Seigneux S, Moll S. Acute interstitial nephritis after treatment with liraglutide. American Journal of Kidney Diseases. 2014;63(2):347.
- 40- de Fátima Pereira W, Brito-Melo GEA, de Almeida CAS, Moreira LL, Cordeiro CW, Carvalho TGR, et al. The experimental model of nephrotic syndrome induced by Doxorubicin in rodents: an update. Inflammation Research. 2015;64(5):287-301.
- 41- Szalay CI, Erdélyi K, Kökény G, Lajtár E, Godó M, Révész C, et al. Oxidative/nitrative stress and inflammation drive progression of doxorubicin-induced renal fibrosis in rats as revealed by comparing a normal and a fibrosis-resistant rat strain. PLoS One. 2015;10(6): e0127090.
- 42- S Lahoti T, Patel D, Thekkemadom V, Beckett R, D Ray S. Doxorubicininduced vivo nephrotoxicity in involves oxidative stress-mediated multiple pro-and anti-apoptotic signaling Current pathways. neurovascular research. 2012;9 (4):282-295.
- 43- Fujimura T, Yamagishi S-i, Ueda S, Fukami K, Shibata R, Matsumoto Y, et al. Administration of pigment epithelium-derived factor (PEDF) reduces proteinuria by suppressing decreased nephrin and increased VEGF expression in the glomeruli of adriamycin-injected rats. Nephrology Dialysis Transplantation. 2008;24(5) :1397-1406.